Role of Serology and Histopathology in Diagnostic of Human Cystic Echinococcosis

Adam Alfaki Mohammad Albadawi^{1*}, Mohammad Baha Eldin Saad,² Safaldin Mohammad Alzain³, Nawal Tagelsir Mohammad Osman⁴, Aida Hassan Gaber⁵, Mawahb Abdelmonem⁶ and Hatim Babaker Osman⁷, Mohammad Eltaveb Ahmed⁸

¹Department of Parasitology, National Public Health Laboratory (NPHL), Ministry of Health; Republic of Sudan; adama027@gmail.com.

²Department of Parasitology; Faculty of Medical Laboratory Science; Omdurman Ahlia, University; Republic of Sudan; mbsaad1@yahoo.com

³Department of Parasitology, National Public Health Laboratory (NPHL), Ministry of Health; Republic of Sudan;

nawaltagelsir@gmail.com

⁴Nawal Tagelsir Mohammad Osman,

nawaltagelsir@gmail.com

⁵Department of Mycology, Faculty of Medicine, University of Khartoum; Republic of Sudan;

aida.gaber@gmail.com

⁶Department of Mycology, Faculty of Medicine, University of Khartoum, Republic of Sudan;

mismail4006@gmail.com

⁷Department of National Public Health Laboratory (NPHL), Ministry of Health; Republic of Sudan; hatimbabiker@gmail.com

⁸Department of National Public Health Laboratory (NPHL), Ministry of Health; Republic of Sudan; m97hmm@gmail.com

¹*Corresponding author: Adam Alfaki Mohammad Albadaw; Department of Parasitology, National Public Health Laboratory (NPHL), Ministry of Health; Republic of Sudan; adama027@gmail.com. Tel. 249122710595

Abstract: Hydatid disease is an important emerging neglected disease worldwide, with significant geographic variation in seroprevalance. The disease is commonly diagnosed on basis of clinical suspicion, imaging and serology. This study was conducted to evaluate our experience with serology in diagnosing hydatid disease in terms of identifying the numbers of patients testing positive for antibodies against Echinococcus, and to study their clinical profile. This study included all patients who tested for anti-Echinococcus IgG antibodies by ELISA in the years 2011-2013. The clinical characteristics of seropositive patients were contrasted with seronegative patients, and the test results were correlated with radiological findings and, where performed, with histopathological studies. Analysis was performed on SPSS. Out of 31 patients evaluated by serology for Echinococcosis during the study period, 7 (22.58%) were seropositive. Liver was the most frequent site involved (24 patients; 77.77%). Second organ the lung 5(16.13%) bone 1(3.23%) and the optic 1(3.22%).Of the 29 patients who also underwent biopsy, all the seven patients with positive biopsy were seropositive, suggesting 100% sensitivity. The specificity was 83.33%, but this might be a lower estimate due to potentially high rate of false-negative biopsies, as all the seropositive patients also had imaging features suggestive of disease. The positive and negative predictive values were 77.77% and 90.90%, respectively. ELISA for detection of antiEchinococcus antibodies is a simple serological test that helps in correlation with imaging finding in the diagnosis and subsequent management of hydatid disease.

Material and methods: A cross sectional study was done on biological material (obtained from haptic and lung hydatid cysts). The viability criteria used were ovoid form invaginated scolices and intact calcareous corpuscles the presences of vibrating movements; and the absence of "vital" staining. The cysts were grouped according to diameter cysts from small cysts to very large size cysts. Descriptive statics for the collection of the prevalence of fertility; analytical statistics for comparison of groups, and multivariate analysis for examination of the association between cyst fertility and clinical variables. Is using to carried out by SPSS programme.

Result: Out of 31 patients evaluated by serology for Echinococcosis during the study period, 7 (22.58%) were seropositive. Liver was the most frequent site involved (24 patients; 77.77%). Second organ the lung 5(16.13%) bone 1(3.23%) and the optic 1(3.22%). Of the 29 patients who also underwent biopsy, all the seven patients with positive biopsy were seropositive, suggesting 100% sensitivity. The specificity was 83.33%, but this might be a lower estimate due to potentially high rate of false-negative biopsies, as all the seropositive patients also had imaging features suggestive of disease. The positive and negative predictive values were 77.77% and 90.90%, respectively.

www.ijeais.org/ijahmr

1

Conclusion: Evaluation ELISA test in sensitivity and specificity, prevalence rates of the fertility of hydatid cysts and viability of protoscoleces and diversity sites location observed in human. And also the conformed diagnosis by histopathology.

Keywords: Human Cystic Echinococcosis, Microscopy; ELISA and histopathology; Sudan

1. Introduction

Hydatidosis is a cycle-zoonotic parasitic infection caused by the Cestodes Echinococcus granulosus, (Lightowlers, et al, 2003). It is an important pathogenic, zoonotic and parasitic infection (acquired from animals) of humans, following ingestion of tapeworm eggs excreted in the faeces of infected dogs. And is a major endemic health problem in certain areas of the world (Moro P., Schantz PM, 2009; -Khanfar, N.; 2004). The disease appears as multiple solid, tumor-like cysts sprouting on the interior and exterior of the organs. The cysts can range in size from 2 to 20 cm, are filled with fluid and can contain many smaller, daughter cysts (Romig; T. et al. 2011). Cystic echinococcosis is globally distributed and found in every continent except Antarctica; (Echinococcosis, WHO, 2017); and also except Iceland and Greenland; The disease is characterized by an almost worldwide distribution causing significant morbidity and considerable socioeconomic impact in highly endemic regions: Significantly reducing meat and milk production as well as causing fertility loss in livestock. (Budke et al. 2013, Budke CM, et al 2006; Thoma, D. and Weible, A. K. 2006, Jenkins, D. J., 2005, Permin and Hanser, J. W., 2004). It is especially prevalent in parts of Eurasia, north and east Africa, Australia, and South America, Communities that practice sheep farming experience the highest risk to humans, (McManus DP,et al;2003). But wild animals can also serve as an avenue for transmission. For example, dingoes serve as a definitive host before larvae infect sheep in the mainland of Australia. (McManus DP,et al;2003). Sled dogs may expose moose or reindeer to E. granulosus in parts of North America and Eurasia. The incidence rate in hospitals is about 1000 times less than the prevalence as only a small proportion of patients who develop severe symptoms seeks medical care. (Grosso G, et al, 2015). As per the recommendation by the World Health Organization, hospital data can be used to measure the prevalence of CE in a population (Sadjjadi SM. 2006; Eckert, J. and Deplazes, P. 2004. Despommier, D,et al,2006; Despommier, D,et al,2006). The presence of these isolated cases in man which is not really normal intermediate host for the hydatid cyst but still having our attention to the importance of hydatid cyst, which could be considered as that occurs in wild animals which are becoming relatively more important as that to human health (King and Hutchinson, 2007).

The fertility of cysts is an important factor that can influence the transmission of E. granulosus. Depending on the nature of infected hosts and the sites of infection, cysts may have different fertility rates. These cysts commonly occur in the lungs and liver, but can be found in any other organ or tissue including bones, spleen, heart, eye, brain,

and genitourinary tract. Anatomo clinical changes are peculiar to localization in the bone (Zlitini, M.et alk 2001) From the anatomopathologic stand point, this localization marks the torpid, insidious progression of the parasite into the bone tissue, leading to a diffuse, extensive, invasive process; so from the clinical stand point, wherever it is localized, its complete surgical eradication is rarely possibly.(Zlitini, M.et al 2001).

Hepatic cysts were more frequent than pulmonary cysts at ratio/or symptomatic cases (Lsrrieu and Finder, 2001; Djuricic; et al 2010), the factors that determine the final anatomic location of cysts are still unknown; however the liver is the organ most frequently infected because oncospheres penetrate the intestinal wall and tend disseminate to liver via the portal vein. Variation in cyst location frequencies observed in diverse studies throughout the world could be due to infection with different species, (Pierangeli; et al; 2007). The germ membrane has less resistance to trauma, presents itself with a great number of nuclei and has a double role: helps the parasite reproduce and secretes the cyst's liquid. This layer permits also the development of "daughter vesicles". The hydatid sand found in the clear liquid has the immunological capacity of response, and both can generate the anaphylactic reaction of the host (Tenguria; RK, Naik; MI. 2014).

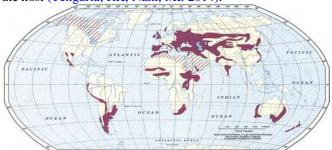

Figure 1. Geographic distribution of hydatid disease Map shows areas in which hydatid disease is endemic due to the transmission of *E granulosus* by means of the dog-sheep cycle (solid red areas). Red stripes indicate areas where transmission occurs by means of alternative life cycles in which carnivores such as wolves and *foxes* serve as definitive hosts and goats, camels, and horses serve as intermediate hosts. Transmission by means of alternative life cycles is common in North Africa, the Middle and Far East, the United States, Canada, and Iceland. *E. granulosus* is transmitted from the intermediate host (sheep) to the definitive host (dogs) by frequent feeding of offal, also referred to as "variety meat" or "organ meat". Consuming offal containing *E. granulosus* can lead to infection; however, infection is dependent on many factors.

The lifecycle of *E. granulosus* involves dogs and wild carnivores as a definitive host for the adult tapeworm. (Moro P, Schantz PM (March 2009). Definitive hosts are where parasites reach maturity and reproduce. Wild or domesticated ungulates, such as sheep, serve as an intermediate host. (Moro P, Schantz PM; March 2009; Torgerson PR, Heath DD 2003). Transitions between life stages occur in intermediate hosts. The larval stage results in the formation of echinococcal cysts in intermediate hosts. (Moro P, Schantz PM (March 2009). Echinococcal cysts are slow growing, (Moro P, Schantz PM (March 2009). but can cause clinical symptoms in humans and be life-threatening. (McManus DP, et al;2003) Cysts may not initially cause symptoms, in some cases for many years. (Moro P, Schantz

PM (March 2009). Symptoms developed depend on location of the cyst, but most occur in the liver, lungs, or both. (McManus DP,et al;2003) When contaminated waste is excreted into the environment, intermediate host has the potential to contract the parasite by grazing in contaminated pasture, perpetuating the cycle. (Torgerson PR, Heath DD; 2003; Lahmar S,et al; 2004)E. granulosus is transmitted from the intermediate host (sheep) to the definitive host (dogs) by frequent feeding of offal, also referred to as "variety meat" or "organ meat". Consuming offal containing E. granulosus can lead to infection; however, infection is dependent on many factors. (McManus DP,et al;2003)

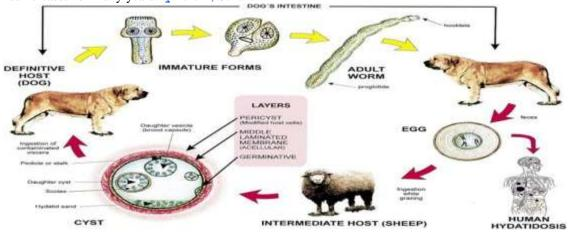

The life cycle of hydatid cyst; Image: CDC.

2. RATIONALE

Hydatidosis is known to occur in Sudan in man as well as animals but the extent of the disease in human population is not known. This is mainly due to the nonspecific clinical presentation and the nonexistence of sensitive and specific diagnostic methods, a part from confirmation at operation. Therefore this study was undertaken to study epidemiology of the disease among human population and to extract antigenic constituents from hydatid cysts in man, and attempt to analyses them and use them as targets for different serological tests for the laboratory diagnosis of hydatidosis in man.

3. OBJECTIVE

- 1. To evaluate the sensitivity and specificity of ELISA test for detection of hydatid disease
- **2.** To carry out the fertility of the cyst and viability of protoscoleces

4. SPECIFIC OBJECTIVES:

1. To collect

the cysts from internal organs (liver, lungs and oth er organs); and aspirate the fluid by centrifugation to separate the protoscoleces and large particles from the fluid for serology diagnosis.

- 2. Examination for macroscopic and microscopic examination for viable or non viable Protoscoleces
- 3. To confirm histological examination of a suspected hydatid cyst with the serology and imaging techniques.

5. MATERIALS AND METHODS

Study design

It is a cross sectional study, in biological material (the fluid from internal organ of the body of the human e.g. liver & lung).

Study area

The study area was conducted at the hospitals of Khartoum state from November 2011- July 2013.

Study period: This study was a analysis of suspected cases of hydatid disease who were tested for presence of IgG antibodies for Echinococcus granulosus by ELISA in years November 2011 - July 2013. Data was collected by attendant patients or suspected patients questionnaire information included (serial numbers; age; marital status; education and level of economic.

. The assay used on all samples was an indirect Enzyme Linked Immunosorbent Assay (ELISA). Sensitivity and specificity of ELISA was calculated using histopathology as standard for those cases where histopathology results were available.

Diagnosis:

Plain radiography, ultrasound, CT, and magnetic resonance imaging (MRI) are the most useful diagnostic tools for detection of hydatid cystic lesions (Ataoglu H, et al 2002). CT and MRI in particular are highly sensitive for the diagnosis of hydatidosis and provide a complete lesion workup (Ataoglu H, et al 2002, Hafsa C, et al, 2008). Magnetic resonance Imaging (MRI scan) - MRI delineates the cyst capsule better than CT scan, as a low intensity on both T1 and T2 weighted images. However, CT scan is better in demonstrating mural calcifications. Laboratory and imaging data are usually sufficient to establish a reliable diagnosis but sometimes they are inconclusive (Brunetti E. et al. 2010). CE diagnosis and monitoring firstly rely on imaging techniques. Ultrasonography (US) standardized classification of stage-specific cystic images has been issued by the WHO Informal Working Group on Echinococcosis (WHO-IWGE) for the diagnosis and the clinical management of CE (Brunetti, E; et al; 2010). Serologic tests such as direct hemagglutination, latex agglutination, immunoelectrophoresis are widely used to confirm the diagnosis; however, they have low sensitivity and specificity (KatilmisH,et al,2007,Bouckaert MM, et al 2000), Raubenheimer EJ, Jacobs FJ.; (2000). Effective serological tests for CE diagnosis would be of great help to define and support cyst status and their evolution (active: CE1, CE2, and CE3b, transitional: CE3a, or inactive: CE4 and CE5) (Brunetti, E; et al; 2010, Hosch, W.et al; 2008).

Purified antigen. Unlike crude antigen, purified antigen is heat stable. The IgG levels had been estimated by the following In-house and standard commercially available kits

In-house ELISA in which microtitration plate was coated with 5 µg/100 µl of crude purified hydatid antigen [16].

The DRG Echinococcus IgG ELISA Kit, a solid phase enzyme-linked immunosorbent assay (ELISA), in which microtiter wells as a solid phase are coated with Echinococcuscrude antigen [17].

NovaLisa IgG ELISA Kitin which the microtiter wells as a solid phase are coated with Echinococcuscrude antigen [18]. Ridascreen Echinococcus IgG KitThe micro test wells are coated with purified antigens i.e Specific IgG ELISA AgB [19].

17.DRG. Echinococcus granulosus IgG (EIA-3472) Manual. 2012; 1-12.

18. NovaLisa TM ECHG 0130 Echinococcus IgG ELISA Kit manual. 1-26.

19.Ridascreen Echinococcus IgG (R-Biopharm AG. Landwehrstr, 54, D-64293 Darmstadt, Germany).

The technique was carried out on formalin fixed paraffinembedded tissues (FFPT) from patients with histologically confirmed *echinococcosis* 2 sections (5 μ m) were prepared from tissue blocks and excess paraffin was removed. Sections were placed in oven for dewaxen for 10 min at 37 °C. After dewaxen rehydration in 100%, 90%, 80% and 70% ethanol was followed by 70% ethanol for 3 min, then, water for 5 min. then stained in Mayer haematoxyline for 5 min. and bluing under tape water for 10 min and 3 minutes in eosin then rinsed 3 times in ascending alcohol and let to dry then mounted by DPX media.

Ethical consideration

Ethical approval for the study was obtained from the Ethical Committee of federal ministry of health, and permission was provided from all hospitals where investigation conducted in addition and informed consent was obtained from each participant prior to interview.

Statistical analysis

Data were analyzed by using the Statically Package for Social Science (SPSS)

Results

Out of 31 patients evaluated by serology for Echinococcosis during the study period, 7 (22.58%) were seropositive. Liver was the most frequent site involved (24 patients; 77.77%). Second organ the lung 5(16.13%) bone 1(3.23%) and the optic 1(3.22%).Of the 29 patients who also underwent biopsy, all the seven patients with positive biopsy were seropositive, suggesting 100% sensitivity. The specificity was 83.33%, but this might be a lower estimate due to potentially high rate of false-negative biopsies, as all the seropositive patients also had imaging features suggestive of disease. The positive and negative predictive values were 77.77% and 90.90%, respectively.

A total of 32 patients were suspected of clinically and/or radiologically suffering from hydatid disease during the study period, and tested for IgG antibodies against hydatid disease. The mean age of all the patients was 45 years (range: 14-80 years). Highest numbers of cases were seen among age group of 31-60 years. Males and females constituted a nearly identical number of patients with suspected hydatid disease (2 and 2, respectively). However, male patients were relatively younger compared to females, with a mean age of 38 and 45 years, respectively. Frequency distribution of age and gender is shown in table (1).

Moreover, several studies have reported that the ultrasonography is more useful in diagnosing cystic Echinococcosis than CT and MRI (Wuestenberg et al., 2014; Stojkovic et al., 2012). When compared with CT scan, MRI has been shown to reproduce the findings of ultrasonography better (Stojkovicet al., 2012).

Histopathology:

Table.1: Comparison of laboratory parameters among patients with suspected Hydatid disease

Variables	Seropositive group (n=14)	Seronegative group (n=40)	p value

Age	<15		
	16-30		
	31-45		
	46-60		
	>60		
Gender	Male		
	Female		

Table.2Comparison of serology results with results of Histopathological evaluation

Serology	Histopathological evidence				
	Positive(Number	of	Negative	Not done	
	case)		(Number of case)	(Number of case)	
Positive(Number ofcases)					
Negative(Number of cases					
Total					

Table (1) show hydatid cysts in different age group against gender

Organ	Gender	< 15	16- 30	31- 45	46 - 60	> 60	Total
		<u> </u>	10 30			4	+
Liver	Male		1	2/1+ve	4/1+ve	4	11
	female	1+ve	2/1+ve	3	1	2	9
Lung	Male	1+ve		1	3	3	8
	Female			1+ve		1	2
Other origin	Male					1	1
	female				1+ve		1
Total		2	3	7	9	11	32

Table 2: show the hydatid cysts were diagnostic by radiography finding majority of the cases were detected by CT scan there were 26 cases and 5 cases by USG and 1 case by MRI. CT is indicated in cases in which US fails due to patient-related difficulties (eg, obesity, excessive intestinal gas, abdominal wall deformities, previous surgery) or disease complications. CT has a high sensitivity and specificity for hepatic hydatid disease. CT may display the

same findings as US. Cyst fluid usually demonstrates water attenuation. Calcification of the cyst wall or internal septa is easily detected at CT. Ultrasonography is the screening method of choice. It is currently the primary diagnostic technique and has diagnostic accuracy of 90%.

Intravenous administration of contrast material is not necessary unless complications are suspected, especially infection and communication with the biliary tree (13).

Table 2: Table shows hydatid cysts in different radiography finding.

Origin	Gender	USG	CT scan	MRI	Total
Liver	Male	3	8		11
	Female	1	11		12
Lung	Male	1	2		3
	Female		2		2
Other origins	Male		1	1	2
	Female		2		2
Total		5	26	1	32

Examination of cyst fertility & viability of protoscoleces Laboratory Protocol

During the course of each operation, the hydatid fluid of the lesion was removed through a trocar and stored separately in sterile receptacles at room temperature. All samples were processed with the same protocol within 2 hours after their extraction in the Parasitology Laboratory. The first step consisted of sedimentation of the hydatid fluid in order to

separate the hydatid gravel. Subsequently samples were taken and subjected to wet mount observation under a light microscope at different powers to evaluate the general characteristic of the protoscoleces, Finally, "vital" staining was applied to the preparations by staining with an aqueous solution of 0.1% eosin from which proceeded a count of protoscoleces and the description of the morphological aspects.

And some of the biopsy fixed in 10% formalin.

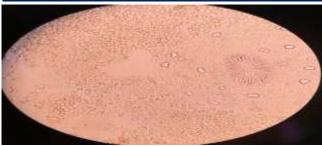

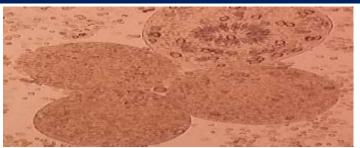

Fig. 1: Wet a mount observation: Significant mass of ovoid protoscoleces can be seen, with their normal structures and calcareous corpuscles intact.

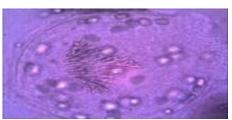

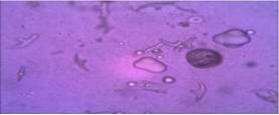

Figure 2: shows the viable protoscoleces and hook let stain by staining with an aqueous solution of 0.1% eosin.

Result of histopathology:

Histopathological characteristics of cystic echinococcosis lesions in humans. Cystic echinococcal lesion in the liver

(HE stain×100); laminated layer; germinal layer; protoscolesis.

1. Specimen (1,4 and 5): Specimen (1) liver tissue, Specimens (4 and 5) lung tissue

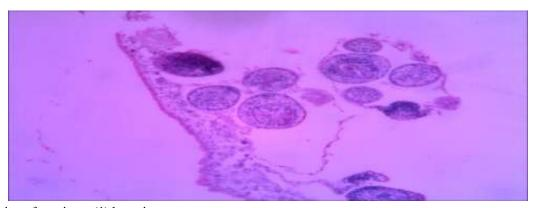

Fig. (1) Section of specimen (1) lung tissue

Diagnosis: Hydatid cyst

Microscopy: section of specimens show cyst wall composed of fibrous laminated layer with inner germinal layer with broad capsule and scolices surrounded by fibrous capsule.

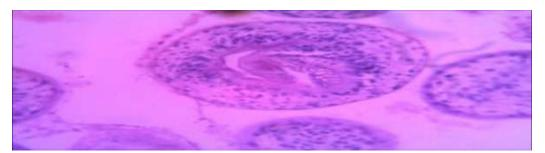

Fig. (2) Section of specimen (4&5) lung tissue

Diagnosis: Hydatid cyst

Microscopy: section of specimens show cyst wall composed of fibrous laminated layer with inner germinal layer with broad capsule and scolices surrounded by fibrous capsule.

Specimen (2): Lung tissue Diagnosis: pyogenic cavity

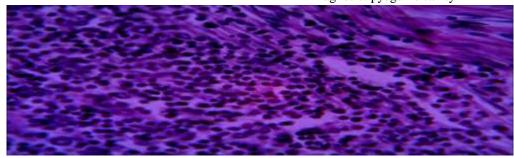

Fig. (3) Section of specimen (2) lung tissue

Microscopy: section show lung tissue with wall composed of inflammatory granulation tissue

with suppuration. NO hydatid cyst. Specimen (4): specimen (3) Lung tissue

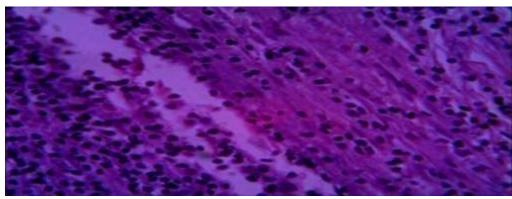

Fig. (4) Section of specimen (3) lung tissue

Diagnosis: pyogenic cavity

Microscopy: section show lung tissue with wall composed of inflammatory granulation tissue with suppuration. No hydatid cyst.

Specimen (3) Lung tissue

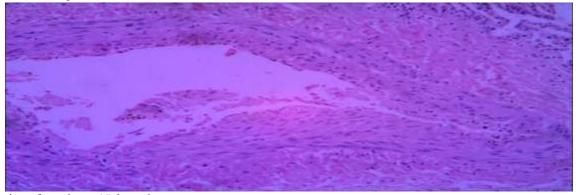

Fig. (5) Section of specimen (6) lung tissue

Diagnosis: Hydatid cyst.

Microscopy: section show lung tissue fibrovascar tissue with inflammatory granulation tissue. No

Hydatid

6. DISCUSSION

This study was conducted on 31 patients of hydatid disease which included (35.48%) serodiagnosis using (purified antigen) of Echinococcus granulosus cyst fluid male patients most of them being farmers 15(48.38%) and female 16(51.61%) the maximum numbers of cases were housewives (table 1). The liver was most common affected organ 24(77.42%), follow by lung 5(16.13%), bone 1(3.23%) and optic 1(3.22%) (Table 2). The higher rate of hepatic infection may be attributed to the fact that liver acts as primary filter in human body and lung is often thought to be the second filter.

Immunodiagnosis is an important tool for diagnosis of CE infection. Thus in addition to imaging techniques a reliable serodiagnosis improves prognosis for patients with cystic Echinococcus. The definitive diagnosis of cystic Echinococcusis by combination of CT scan or MRI with serological testing, the detection of circulating E. granulosus in sera is less sensitive than antibody detection which remains the method of choice. (Zhang, W. et al 2003).insensitive and non-specific tests like Casoni intradermal test, complement fixation test, latex agglutination test and indirect haemagglutination test have been replaced by ELISA, indirect immunofluoresence antibody test, immunoelectrophoresis and immunoblotting (Lightowles MW, and Gottstein B. 1995). Among these ELISA for detection of IgG antibodies is most commonly used. It considered being highly sensitive and specific in detecting anti-Echinococcus antibodies irrespective of the site of cyst localization (Wattal C, et al, 1986).

In similar study by Wattal et al, among purified antigens ELISA for IgG was the most sensitive (96.5%) in comparison to our study which showed almost sensitivity of 100% (Wattal C, et al, 1986). These results are similar to those obtained by (Kaddah et al 1992). The sensitivity and specificity of diagnosis of most of the tests varied considerably according to the nature, purity, and quality of antigen, according to the nature of the immunoglobulins (e.g. isotypes), and according to the sensitivity methodology chosen (Gottstein B. 1992).the reported high sensitivity of tests using purified antigens was produced in this study in our laboratory. Moreover, several studies have reported that the ultrasonography is more useful in diagnosing cystic Echinococcosis than CT and MRI (Wuestenberg et al., 2014; Stojkovic et al., 2012). When compared with CT scan, MRI has been shown to reproduce the findings of ultrasonography better (Stojkovicet al., 2012). Immunological investigations are always considered complimentary to imaging in diagnosing Echinococcosis due to lack of sensitivity and specificity. Antibody response in case with Echinococcosis infection largely depends on various factors such as the stage of disease, site of involvement, etc. Therefore false negative results are seen in cases of small cysts, calcified cysts, extra hepatic cysts and cysts in privileged sites (Manzano-Románet al., 2015; Floreaet al., 2011). Immunodiagnostic

tests are also used for treatment monitoring in addition to primary diagnosis. IgG4 subset estimation is a good marker for treatment outcome; the levels decrease immediately after surgery and remain high in case of recurrent disease (Zhang et al., 2003). Hydrated cyst fluid (HCF), extracts from protoscolises, larval forms and adult worms are potential antigenic sources for the serological diagnosis of hydatid disease. Antigen B and antigen 5 are the most common constituents of HCF which are used for development of immunological tests. Among these, antigen B is a better antigen as compared to antigen 5 with respect to cross reactivity (Sarkariet al., 2015). Detection of specific IgG subclasses have also shown to have diagnostic significance. Specific IgG4 isotype is shown to be associated with active disease and has been shown as a good prognostic marker in many studies (Sarkariet al., 2015; Manzano-Román et al., 2015).

Histopathological examination of a suspected hydatid cyst is confirmatory, but is not routinely performed, as imaging and serological tests are usually diagnostic, and it has been considered that biopsy harbors the risk of anaphylaxis, and dissemination of disease. However, it may be of benefit in confirming diagnosis when other tests are ambiguous, or in cases with presentation at unusual sites. More than half of the patients in our study underwent histopathological evaluation, of which only 7 were reported positive. In comparison with histopathology, serology had100% sensitivity, but a lower measured specificity of 81%. However, it must be noted that all the 13 seropositive patients' had evidence of hydatid cyst on imaging, suggesting a possibly increased false negative rate on histopatholgical evaluation due to unexplained reasons.

7. CONCLUSION

Serology for detection of antibodies against hydatid disease is infrequently utilized. However, it is a simple test to confirm the diagnosis, and proved to be robust in our experience, with 100% sensitivity when compared with imaging and/or histopathology. The calculated specificity of 81.8% when compared to biopsy is likely an underestimation, as serology results correlated with imaging endings in all of the seropositive patients.

8. COMPETING INTERESTS

The authors declare that they have no competing interests.

9. AUTHOR'S CONTRIBUTION

AAMA was collected hydatid cysts, examined macroscopic and microscopic for the cysts, for the location, size, and is it fertile, also viability of protoscolsces and prepared the antigen. MHB was designed them and prepared the final manuscript, NTEO analyzed the final manuscript; MAM is director of the lab. Was helped with her experience, and AHG was competent and helped in the practical, HBO helped in the preparation of antigen.

10. ACKNOWLEDGEMENT

Authors Would like to thanks the colleagues who helped me in performing this study particularly to their cooperation for collecting hydatid cysts samples from hospitals in Khartoum state. This study was made possible by invaluable assistance provided by Mr. Hatim Babeker Osman is director of Poilo Lab. At the authors are very grateful to Miss: Aida Hassan Gaber and Mawheb Abdelmoneim, Mycology Department, University of Khartoum.

REFERENCES

- [1] Ameur A, Lezrek M, Boumdin H, et al.(2002;) Hydatid cyst of the kidney based on a series of 34 cases. Prog Urol 12 (3):409-14.
- [2] Ataoglu H, Uckan S, Oz G, Altinörs N. (2002). Maxillofacial hydatid cyst. J Oral Maxillofac Surg.; 60: 454-456
- [3] Barbieri, M., V. Fernandez, G, Gonzalez, V. M., and Nieto A. (1998). Diagnostic evaluation of a synthetic peptide derived from a novel antigen B subunit as related to other available peptides and native antigens used for serology of cystic hydatidosis. Parasite Immunology Journal 20:51-61
- [4] Bouckaert MM, Raubenheimer EJ, Jacobs FJ.(2000). Maxillofacial hydatid cysts.Oral Surg Oral Med Oral Pathol Oral RadiolEndod; 89: 338-342.
- [5] Brunetti E, Kern P, Vuitton DA, (2010). "Expert consensus for the diagnosis and treatment of cystic and alveolar echinococcosis in humans," Acta Tropica, vol. 114, no. 1, 1–16,
- [6] Budke CM, Deplazes P, Torgerson PR (2006) Global socioeconomic impact of cystic echinococcosis. Emerg Infect Dis 12:296–303
- [7] Budke CM, Carabin H, Ndimubanzi PC, Nguyen H, Rainwater E, Dickey M, Bhattarai R, Zeziulin O, Qian M-B (2013) A systematic review of the literature on cystic echinococcosis frequency worldwide and its associated clinical manifestations. Am J Trop Med Hyg 88:1011–1027.
- [8] Cooney, RM, Flanagan KP, & Zehyle, E. (2004) Review of surgical management of cystic hydatid disease in a resource limited setting: Turkana, Kenya. *Euro J of Gastroenterology & Hepatology*. **16**(11): 1233–1236
- [9] Despommier, D; RW Gwadz, PJ Hotez and CA Knirsch. (2006). Parasitic Diseases. 5th ed. New York: Apple Trees Production, LLC. 2006
- [10] Djuricic SM, Grebeldinger S, Kafka DI, Djan I, Vukadin M, Vasiljevic ZM (2010) Cystic echinococcosis in children—the seventeen-year experience of two large medical centers in Serbia. Parasitol Int 59:257–261
- [11] Dopchiz MC, Elissondo MC, Rossin MA, Denegri G (2007) Hydatidosis cases in one of Mar del Plata hospitals, Buenos Aires, Argentina. Rev Soc Bras Med Trop 40:635–639

- [12] Echinococcosis, WHO Headquarter Geneva, Switzerland 15 - 16 December 2016, 28 March 2017
- [13] Eckert, J. and Deplazes, P. (2004). Biological, epidemiological, and clinical aspects of echinococcosis, a zoonosis of increasing concern," Clinical Microbiology Reviews, 17(1):107–135.
- [14] Gharde P, Wagh DD, Patil A. (2012). Left renal hydatid cyst presenting as hematuria and macroscopic hydatiduria since last ten years. Trop Parasitol; 2:58-60.
- [15] Florea, A., Vlad, L., Cozma, V., Coroiu, Z. (2009). Serological diagnosis of cystic echinococcosis by the ELISA technique, in the cases hospitalized in the surgical clinic no. III and internal medicine no. III of Cluj-Napoca, during October 2006 –December 2009. Sci. Parasitol., 12(3):167-71.
- [16] Gogus, C, Safak, M, Baltaci, S, Turkjolmez, Z. ((2003). Isolated renal hydatidosis: Experience with 20 cases. J. Urol. 169: 186-189
- [17] Gottstein B, (1992). Molecular and immunological diagnosis of Echinococcosis . clin Microbiol., Rev. 5: 248-261
- [18] Grosso G, Gruttadauria S, Biondi A, Marventano S, Mistretta A. (2012). Worldwide epidemiology of liver hydatidosis including the Mediterranean area. World J Gastroenterol; 18:1425-37.
- [19] Hafsa C, Ben Alaya T, Kriaa S, Jerbi S, Golli M, Hamdi MH, et al.(2008). Maxillo-facial location of hydatic cyst.Ann OtolaryngolChirCervicofac.; 125: 160-163.
- [20] Hashemi, S. Tahar, G.R. and Razmi, G.R. (2009) antibody response against hydatid fluid, Protoscoleces and all body of Echinococcus granulosus antigens in lambs. Iranian Journal of Veterinary Researches shiaz University. Volume 10, no. 3. Serial No. 28, 2009.
- [21] Herrera, A.; Martinez A.A. (2003) Extraspinal bone hydatidosis, J Bone Joint Surg Am., 85 1790-1794.
- [22] Hosch W, Junghanss T, Stojkovic M, Brunetti E, Heye T, et al. (2008) Metabolic viability assessment of cystic echinococcosis using high-field 1H MRS of cyst contents. NMR
- [23] Larrieu EJ, Frider B (2001) Human cystic echinococcosis: contributions to the natural history of the disease. Am J Trop Med Parasitol 95:679–687
- [24] Lightowlers, M. W.; Gauci, C. G.; Chow, C.; Drew, D. R.; Gane, C. S. M.; Heath, D. D.; Jackson, D. C.; Dadley, D. L. and Read, A. J. (2003). Molecular and genetic characterization of the host-protective oncosphere antigen of taeniid cestode parasites. Inter. J. for Paras.(331):1207-1217.
- [25] Lahmar S, Debbek H, Zhang LH, et al. (May 2004). "Transmission dynamics of the Echinococcus granulosus sheep-dog strain (G1 genotype) in camels in Tunisia". Vet. Parasitol. 121 (1–2): 151–6.
- [26] Li D, Gao Q, Liu J, Feng Y, Ning W, Dong Y, etal.(2015). Knowledge, attitude, and practices (KAP) and risk factorsanalysis related to cystic echinococcosis

- among residentsin Tibetan communities, Xiahe County, Gansu Province, China. Acta Trop; 147:17-22
- [27] Lightowlers MW, Gottstein B.(1995). Echinococcosis/hydatidosis: antigens, immunological and molecular diagnosis. In: Thompson RCA, Lymbery AJ, editors. *Echinococcus* and hydatid disease. Wallingford, UK: CAB International; 355-410.
- [28] Luke N, Francis E, MichealLO, Clovice K, Ludwig S, Micheal O, (2013). A survey of potential risk factors associated with cystic echinococcosis in pastoral communities in Kasese distract, Uganda. Adv Trop Med Public Health Int 2013;3:10-24.
- [29] Kurul IC, Topcu S, Altinok T, Yazucu U, Tastepe I, Kaya S, Cetin G (2002) One-stage operation for hydatid disease of lung and liver: principles of treatment. J Thorac Cardiovasc Surg 124:1212–1215
- [30] Jenkins, D. J. (2005). Hydatid control in Australia: where it began, what we have achieved and where to from here. International Journal for Parasitology, 35(7):733–740
- [31] Kaddah MH, Maher KM, Hassanein HI, Farrag AL, Shaker ZA, Khalafallah AM, (1992).evaluation of different immunodiagnosis techniques for diagnosis of hydatidosis in Egypt. J Egypt Soc. Paraitol. 22: 653-665.
- [32] Katilmiş H, Oztürkcan S, Ozdemir I, Adadan Güvenç I, Ozturan S,(2007). Primary hydatid cyst of the neck. Am J Otolaryngol.; 28: 205-207.
- [33] Khanfar N., (2004). Hydatid disease: a review and update. Current Anaesthesia & Critical Care, 15, 173–183
- [34] King S and Hutchinson GW (2007). Hydatids you, too, can be affected. Primefact 475 NSW Department of Primary Industries.
- [35] Manzano-Román, R., Sánchez-Ovejero, C., Hernández-González , A., Casulli, A., Siles-Lucas, M. 2015. Serological diagnosis and follow up of human cystic echinococcosis: a new hope for the future? Biomed.Res.Int., 428205.
- [36] McManus DP, Zhang W, Li J, Bartley PB (October 2003). "Echinococcosis". Lancet. 362 (9392): 1295–304
- [37] Meziane, A. Bachechar N., Benkirane, A. Ouadfel, J. (1987). Hydatid cyst of pelvis: a case report Acta Orthop Belg., 53, 517-519
- [38] Moro P., Schantz PM. (2009). Echinococcosis: a review- International Journal of Infectious Diseases, 13, 125—133.
- [39] Nyakarahuka L, Lalobo-Oryema M, Kankya C, SiefertL,Ocaido M, Ejobi F, (2012). Knowledge, attitude and practices towards cystic echinococcosis in pastoral communi-ties in Kasese district. Adv Trop Med Public Health Int; 2:32-9
- [40] Oba P, Ejobi F, Omadang L, Chamai M, Okwi AL, OthienoE, etalm (2016). Prevalence and risk factors of Echinococcus granulosus infection in dogs in Moroto

- and Bukedea districts in Uganda. Trop Anim Health Prod; 48:249-54.
- [41] Ozkan, H. Y. Dogramaci, O. Kose, E. Esen, H. Erdem, M. Komurcu; (2008). Primary hydatid cyst of the humerus Ann Acad Med., 37, pp. 440-441
- [42] Permin and Hanser, J. W. (2004). Review of echinococcosis a zoonotic parasitic disease. http://www.fao.org/docrep/t 1300t/t/1300Tom.htm.
- [43] Pierangeli NB, Soriano SV, Roccia I, Giménez J, Lazzarini LE, Grenóvero MS, Menestrina C, Basualdo JA (2007) Heterogeneous distribution of human cystic echinococcosis after a long-term control program in Neuquén, Patagonia Argentina. Parasitol Int 56:149–155
- [44] Romig, T, Omer, RA, Zeyhle, E et al.(2011)' Echinococcosis in sub-Saharan Africa: emerging complexitiy. Vet Parasitol. 2011; 181: 43–47.
- [45] Raubenheimer EJ, Jacobs FJ. (2000); Maxillofacial hydatid cysts. Oral Surg Oral Med Oral Pathol Oral Radiology Endodontology. 89: 338-342.
- [46] Sadjjadi SM.(2006). Present situation of echinococcosis in the Middle East and Arabic North Africa. Parasitol Int.; 55 Suppl: S197-S202.
- [47] Sarkari, B., Rezaei, Z. (2015). Immunodiagnosis of human hydatid disease: where do we stand? World J.Methodol., 5(4):185-95.
- [48] Schantz PM, Wang H, Qiu J, Liu FJ, Saito E, Emshoff A, etal,(2003). Echinococcosis on the Tibetan Plateau: Prevalence and risk factors for cystic and alveolar echinococcosis in Tibetan populations in Qinghai Province, China. Parasitology; 127 Suppl: S109-20
- [49] Shah KJ, Ganpule AP, Desai MR. (2009). Isolated renal hydatid cyst managed by laparoscopic transperitoneal nephrectomy. Indian J Urol; 25:531-3.
- [50] Stojkovic ,M., Rosenberger,K., Kauczor,H.U., Junghanss,T., Hosch,W. (2012). Diagnosing and staging of cystic echinococcosis: how do CT and MRI perform in comparison to ultrasound? PloSNegl.Trop.Dis., 6(10):e1880.
- [51] Tenguria RK, NAIK MI. (2014). Evaluation of human cystic echinococcosis before and after surgery and chemotherapy by demonstration of antibodies in serum. Annals of parasitology, 60.4.
- [52] Thoma, D. and Weible, A. K. (2006). Echinococcus multilocularis a zoonosis of anthropogenic environments. Journal of Helminthology,80 (2): 207–212.
- [53] Torgerson PR, Heath DD (2003). "Transmission dynamics and control options for Echinococcus granulosus". Parasitology. 127 (7): S143–58.
- [54] Turgut AT, Ödev K, Kabaalioğlu A, Bhatt S, Dogra VS,(2009). Multitechnique evaluation of renal hydatid disease. AJR Am J Roentgenol; 192(2):462–467
- [55] Tuzun, M. Hekimoglu. (2002), CT findings in skeletal echinococcosis Acta Radiol., 43 p. 533
- [56] Vatankhah, A., Assmar, M., Shokrgozar, M.A., Taghavi Hussein, S.A. and Esmaeili Rastaghi, A.R (2004).

- Introduction of an Indirect Haemagglutination Test as a rapid Diagnostic method in Comparison with ELISA using antigen B for diagnosis of Human Hydatid Disease. Iranian Journal public Health, volume 33, No. 4, pp.16-25
- [57] Wachira TM, Macpherson CNL, Gathuma JM, (1991). Release and survival of Echinococcus eggs in different environments in Turkana and their possible impact on the incidence of hydatidosis in man and livestock. J. Hemintholol.; 65:55-61
- [58] Wattal, C,Malla N, Khan IA, Agarwal SC. (1986). Comparative evaluation of enzyme linked immunosorbent assay for the diagnosis of pulmonary Echinococcosis. J Clin. Microbiol. 24: 41-46
- [59] Wang Q, Huang Y, Huang L, Yu W, He W, Zhong B, etal, (2014). Review of risk factors for human echinococcosis prevalence on the Qinghai-Tibet Plateau, China: A prospective for control options. Infect Dis Poverty 2014;3:3
- [60] Wani NA, Kousar TL, Gojwari T, Robbani I, Singh M, zan AR, et al.(2011). Computed tomography findings in cerebral hydatid disease. Turkish Neurosurg; 21: 347-351.
- [61] Wuestenberg, J., Gruener, B., Oeztuerk, S., Mason, R.A., Haenle, M.M., Graeter, T. et al. (2014). Diagnostics in cystic echinococcosis: serology versus ultrasonography. Turk, J. Gastroenterol., 25(4):398-404.
- [62] Yang YR, Ellis M, Sun T, Li Z, Liu X, Vuitton DA, etal ,(2006). Unique family clustering of human echinococcosis cases ina Chinese community. Am J Trop Med Hyg; 74:487-94.
- [63] Zlitini, M. K. Ezzaoula, H. Lebib, M. Karray, M. Kooli, M. Mesteri, (2001). Hydatid cyst of bone: diagnosis and treatment World J Surg., 25; 75-82
- [64] Wuestenberg, J., Gruener, B., Oeztuerk, S., Mason, R.A., Haenle, M.M., Graeter, T. et al. (2014). Diagnostics in cystic echinococcosis: serology versus ultrasonography. Turk, J. Gastroenterol., 25(4):398-404.
- [65] Zhang, W., Li, J., McManus, D.P. (2003). Concepts in immunology and diagnosis of hydatid disease. Clin. Microbiol. Rev., 16(1):18-36.
- [66] Zhang, W., Wen, H., Li, J., Lin, R., McManus, DP. (2012). Immunology and immunodiagnosis of cystic echinococcosis: an update. Clin. Dev. Immunol., 101895. Available from: doi:10.1155/2012/101895